

Clinical Observations, Hematological Profile, Serological Testing, and Molecular Detection of *Ehrlichia canis* in Veterinary Clinics in Bali, Indonesia

I Nyoman Suartha¹, Anak Agung Sagung Istri Pradnyantari², I Gusti Made Krisna Erawan¹ and I Gusti Ngurah Kade Mahardika³

¹ Department of Clinical Veterinary, Faculty of Veterinary Medicine, Udayana University, Denpasar Bali Indonesia

² Veterinary Clinic Kuta, Kedonganan Badung Bali Indonesia

³ Laboratory of Molecular Biology, Faculty of Veterinary Medicine, Udayana University Denpasar Bali Indonesia

*Corresponding author: nyoman_suartha@unud.ac.id

Article History: 22-542

Received: 23-Feb-22

Revised: 22-Mar-22

Accepted: 14-Apr-22

ABSTRACT

Ticks of Rhipicephalus species can serve as a vector for transmitting the Zoonotic Ehrlichiosis disease from dogs to humans. In Indonesia, epidemiological data on the prevalence of *Ehrlichia canis* are very limited. The incidence of Ehrlichiosis is usually reported based on clinical symptoms and serological results. In contrast, accurate diagnosis mainly relies on microscopic examination of a stained blood smear and polymerase chain reaction (PCR). The present study was conducted to evaluate the correlations among clinical observations, hematological profile, serological testing, and molecular detection of *E. canis* in dogs examined at different animal clinics in Bali, Indonesia. We collected 109 samples from Ehrlichiosis suspected dogs. The disease in these dogs was confirmed through a hematological profile, serologically, and PCR test. The hematological examination was performed with ICUBIO iCell-800Vet. We did a serological examination with Rapid Test BioNote© *E. canis*. DNA extraction was carried out with DNeasy Blood and Tissue Kit product Qiagen. PCR amplification was performed with Personal Thermal Cycler MJ Mini BIO-RAD. The results revealed that clinical signs such as epistaxis, fever, and pale mucous membranes were strongly associated with serological detection of *E. canis*. In contrast, none of these signs was significantly correlated with PCR detection of *E. canis*. Total erythrocytes counts were significantly associated with serologic detection. The total erythrocytes, thrombocytes, and hemoglobin levels were significantly associated with PCR detection. The 16S-rDNA, collected from PCR and amplified, showed the *E. canis* gene, indicating that *E. canis* organisms were found in Bali. *E. canis* Bali is one cluster with clusters from South America, Europe, and Asian countries like Thailand, Taiwan, Japan, and Israel. In conclusion, *E. canis* infection was confirmed through clinical, serological, and molecular approaches in dogs in Bali, Indonesia.

Key words: *E. canis*, clinical signs, hematology, serology, molecular detection.

INTRODUCTION

Ticks of Rhipicephalus species can serve as a vector for transmission of the Zoonotic Ehrlichiosis disease from dogs to humans (Nair et al. 2016; Obaidat and Alshehabat 2018). Dog Ehrlichiosis disease (*Canine Monocytic Ehrlichiosis*) is caused by *Ehrlichia canis* spp. (Harrus and Warner 2011; Harrus 2015; Cetinkaya et al. 2016). Incidences of Canine Monocytic Ehrlichiosis have been reported worldwide (Sainz et al. 2015; Kubo et al. 2015; Ybanez et al. 2018; Piratae et al. 2019). In Indonesia, epidemiological data on the prevalence of *E. canis* are very limited. The reports regarding the incidence of Ehrlichiosis are usually based on clinical symptoms, and

results of serological test kits (Hadi et al. 2016; Erawan et al. 2017).

The most common clinical signs of Ehrlichiosis include inappetence, lethargy, fever, epistaxis, and pale mucosa. Hematological profile is characterized by microcytic normochromic anemia, leucocytosis, and lymphocytosis. Hemolytic anemia and thrombocytopenia can also be seen (da Silva et al. 2012; Saeng-Chuto et al. 2016; Zhang et al. 2018; Piratae et al. 2019). The affected dogs have history or the presence of tick infestation (Ybanez et al. 2016; Erawan et al. 2017).

The diagnosis of dog blood parasites by private veterinary practitioners is mostly based on clinically signs, and use of serological diagnostic test kits

Cite This Article as: Suartha IN, Pradnyantari AASI, Erawan IGMK and Mahardika IGK, 2023. Clinical observations, hematological profile, serological testing, and molecular detection of *Ehrlichia canis* in veterinary clinics in Bali, Indonesia. International Journal of Veterinary Science 12(1): 18-23. <https://doi.org/10.47278/journal.ijvs/2022.162>

(Mylonakis et al. 2014). In clinical veterinary practice with more tools, complete diagnosis based on microscopic examination of blood smears, complete blood count, and molecular approaches, is carried out at veterinary hospitals. Each of these diagnostic techniques has its own advantages and disadvantages. Clinical signs are very common and can be the result of various disease processes. Examination of blood smears has low sensitivity, particularly in cases with low parasitemia, and it also requires an experienced examiner (Sainz et al. 2015; Azhahianambi et al. 2018; Rucksaken et al. 2019). A serological diagnostic kit has been used for diagnosis of *Ehrlichia* spp. to detect antibodies against the parasite after onset of the infection (Kottadamane et al. 2017; Mitta et al. 2017; Piratae et al. 2019). Polymerase chain reaction (PCR) is a widely used molecular technique to confirm blood parasite infection due to its high sensitivity and specificity (Liu et al. 2016; Csokai et al. 2017; Yuasa et al. 2017; Konto et al. 2017; da Costa et al. 2019); Kovacevic et al. 2018; Rucksaken et al. 2019).

This study was conducted to investigate possible correlations among different diagnostic techniques like clinical signs, haematological profile, serological diagnostic kits, and molecular techniques. The main goal of this article was to provide a practical guideline for veterinary practitioners on the diagnosis, treatment, and prevention of Ehrlichiosis in dogs.

MATERIALS AND METHODS

Ethical Approval

The procedures performed in this study were guided by the principles of animal welfare, Animal Welfare Act of the Faculty of Veterinary Medicine, Udayana University, Bali, Indonesia.

Research Design

The present study was a cross sectional project, which involved testing of suspected dogs from selected veterinary clinics for *Ehrlichia* spp. Health profile of dogs, presenting clinical signs, hematological parameters, serological data, and findings of molecular technique were recorded.

Research Subjects and Environment

A total of 109 dogs, regardless of sex, age, and breed, which had been suspected for Ehrlichiosis, were selected on the basis of health criteria including fever, pale mucosa, inappetence, epistaxis, and the presence or history of tick infestation. All dogs that were admitted to the clinics in 2019 that showed any clinical sign of Ehrlichiosis such as fever, anemia, and epistaxis were sampled. The samples were taken in all seven private veterinary clinics in Bali, Indonesia, including Kedonganan Vet Clinic, Seminyak Vet Clinic, Nusa Dua Vet Clinic, Pecatu Vet Clinic, Denpasar Vet Clinic, Ubud Vet Clinic and Dangan Carik Tabanan Vet Clinic. They were subjected to routine examination of blood (hemoglobin concentration, red blood cell count, thrombocytes count, and white blood cell count), serologically test kit, and PCR testing. The hematological examination was performed at the Laboratory of Internal

Medicine, Faculty of Veterinary Medicine, using ICUBIO iCell-800Vet. The serological examination was performed at the respective clinic with Rapid Test BioNote[®] *E. canis*. DNA extraction and PCR testing were performed at the Indonesian Biodiversity Research Centre (IBRC), and Biomedical Laboratory of the Faculty Veterinary Medicine, Udayana University, Bali, Indonesia.

Clinical Signs

Physical examination of experimental dogs was carried out to record all clinical signs suggestive of Ehrlichiosis. Inclusion criteria for clinical signs included fever, pale mucosa, epistaxis, and the history or the presence of tick infestation.

Sample Collection and Processing

Blood samples were aseptically collected from the cephalic vein of experimental dog, and were divided into aliquots for DNA extraction and complete blood counts (in the sterile ethylene diamine tetra acetic acid tube) and serological tests by using commercial kit (Antigen Rapid, Bionote Inc., Hwaseong, South Korea). Blood samples for DNA extraction were stored at -20°C until further use.

DNA Extraction

DNA extraction was performed using DNeasy Blood & Tissue Kit (Qiagen), following the procedures recommended by the manufacturer. Briefly, 20 μL protease K were mixed with 100 μL whole blood with anti-coagulant. AL buffer (200 μL) was added and vortexed, then incubated for 10s at 56°C . Then absolute ethanol (200 μL) was added to the mixture and vortexed. The mixture was then pipetted to DNA-easy minispinn column provided and centrifuged at 8000rpm for one minute. The column was added with 500 μL Buffer AW1 and recentrifuged for one minute at 8000rpm. The column was added further with 500 μL Buffer AW2 and recentrifuged for three minutes at 14000rpm. Buffer AE of 200 μL was added to the column for elution in a new Eppendorf tube and incubated for one minute at room temperature and centrifuged for one minute at 8000rpm. The flow trough was collected and stored at -20°C until further use (Kubo et al. 2015).

PCR Profile

The primer for *E. canis* detection was designed based on database of 16S-rRNA downloaded from GenBank. The sequences were Canis_668F 5'-CTATCTGG TTCGATACTGACA-3' and Canis_1224R 5'-ATGRATT AGCTAAACCTTGCGGTC-3 for forward and backward primer, respectively. Primer was designed at Biomedical Laboratory, Faculty of Veterinary Medicine, Udayana University. The PCR was conducted with the mixture of Taq Plus PCR Master Mix 5mM (0.1U/ μL Taq Plus Polymerase, 500 μM dNTP, 20mM Tris-HCl (pH 8.3), 100mM KCl, 2mM MgCl₂), 3mM ddH₂O, 1 μL extracted DNA, 1.8 μL of each primer in the concentration of 10 μM . Amplification was performed with Personal Thermal Cycler MJ Mini BIO-RAD. After initial heating at 95°C for 7s, 40 cycles were conducted with denaturation at 94°C for 45s; annealing at 50°C for 45s, and elongation at

72°C for one second. PCR products were identified by 1% agarose gel stained with ethidium bromide and visualized under ultraviolet light. DNA product was subjected to sequencing at 1st Base, Malaysia using automatic Sanger's protocol.

Data Collection and Analysis

Hematological profile, clinical signs, serology kit values and PCR values of the experimental dogs were recorded and encoded in Microsoft Excel, using appropriate variable coding. Data were imported into the statistical software SPSS version 25 (IBM) and subjected to non-parametric statistics.

RESULTS

Clinical Signs of Ehrlichiosis

A total of 109 dogs showed clinical signs of infection with *Ehrlichia* spp. Among these, 58.7% (64/109) were positive for *E. canis* antibodies, while 15.63% (10/64) showed positive reaction with PCR. Clinical signs recorded were epistaxis, fever, pale mucosa, infection with tick *Rhipicephalus* spp. and a history of infection with tick *Rhipicephalus* spp. These clinical signs were seen either singly or in combination of two or more signs. Among dogs which were positive for *E. canis* antibodies,

6.4, 29.4, 17.69 and 34.38% had epistaxis, fever, pale mucous membranes, and were infected with ticks, respectively. Among samples that were positive for PCR, two showed clinical signs of epistaxis, six had fever, five exhibited pale mucous membranes, and four were infected with ticks (Table 1).

Hematological Profile

The following blood profile were recorded in dogs which were positive for *E. canis* antibodies, 1.83, 6.42, 26.61, 44.77, 2.75, and 22.94% had leukopenia, leukocytosis, anemia, thrombocytopenia, thrombocytosis, and hemoglobinemia, respectively. Meanwhile, among the dogs that were positive in PCR, 3.33, 7.81, 1.56, 3.12, and 7.81% had leukocytosis, anemia, polycythemia, thrombocytopenia and hemoglobinemia, respectively (Table 2).

PCR Amplifications

The length of the amplified *E. canis* PCR product was 556bp (Fig. 1), while the readable sequence was 536bp. The results of the Basic Local Alignment Search Tool (BLAST) showed that the resulting sequence was the 16S-rRNA gene, with 100% homology and 100% query cover after matching with Gen Bank data (Fig. 2).

Table 1: Association of clinical signs, serologic detection, and PCR detection of *Ehrlichia canis* in dogs admitted to animal clinics in Denpasar, Bali, Indonesia

Parameter	Serological detection						Molecular detection					
	(+)		(-)		Total	P Value	(+)		(-)		Total	P value
	N	%	n	%			N	%	N	%		
Epistaxis												
Yes	7	6.4	3	2.8	10	0.000*	2	1.83	6	5.50	8	0.227
No	57	52.3	42	38.5	99		8	7.34	48	44.03	56	
Temp(°C)												
38.0-39.2	32	29.4	23	21.1	55	0.221	4	3.67	26	23.85	30	0.118
>39.2	32	29.4	22	20.2	54		6	5.50	28	25.69	34	
Mucosa												
pink	44	40.7	31	28.7	75	0.000*	5	4.59	37	33.93	42	0.774
Pale	20	17.6	14	13.0	34		5	4.59	17	15.59	22	

*P<0.05

Table 2: Association of hematologic values, serologic detection, and PCR detection of *Ehrlichia canis* in dogs admitted to animal clinics in Denpasar, Bali, Indonesia

Parameters	Serological detection						Molecular detection					
	(+)		(-)		Total	P Value	(+)		(-)		Total	P Value
	N	%	N	%			N	%	N	%		
Total Leukocytes												
Leukopenia	2	1.83	6	5.50	8	0.116	0	0.0	6	9.38	6	0.083
Leukocytes normal	55	50.46	38	34.86	93		8	12.5	41	64.06	49	
Leukocytosis	7	6.42	1	0.92	8		2	3.13	7	10.94	9	
Total Erythrocytes												
<Normal	29	26.61	15	13.76	44	0.027*	5	7.81	25	39.06	30	0.000*
Normal	31	28.44	30	27.52	61		4	6.25	26	40.63	30	
>Normal	4	3.67	0	0.00	4		1	1.56	3	5.56	4	
Total Thrombocytes												
Thrombocytopenia	27	24.77	14	12.84	41	0.194	2	3.12	26	40.63	28	0.022*
Thrombocyte normal	34	31.19	30	60.55	64		8	12.5	25	39.06	33	
Thrombocytosis	3	2.75	1	0.92	4		0	0.0	3	4.69	3	
Total Hemoglobin												
<Normal	25	22.94	15	13.76	40	0.242	5	7.81	21	32.81	26	0.004*
Normal	35	32.11	29	26.61	64		5	7.81	29	45.31	34	
>Normal	4	3.67	1	0.92	5		0	0.0	4	6.25	4	

*P<0.05.

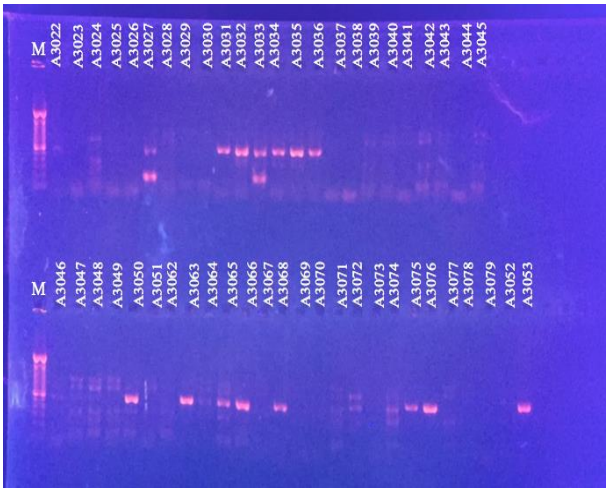

Fig. 1: The result of PCR of 16S-rDNA of suspected *Ehrlichia canis* infection from dogs admitted to animal clinics in Bali Indonesia. M is a 100-bp DNA ladder (Invitrogen). PCR products were electrophoresed in 1% agarose gel and stained with ethidium bromide. Only those with sharp bands at expected position were regarded as positive.

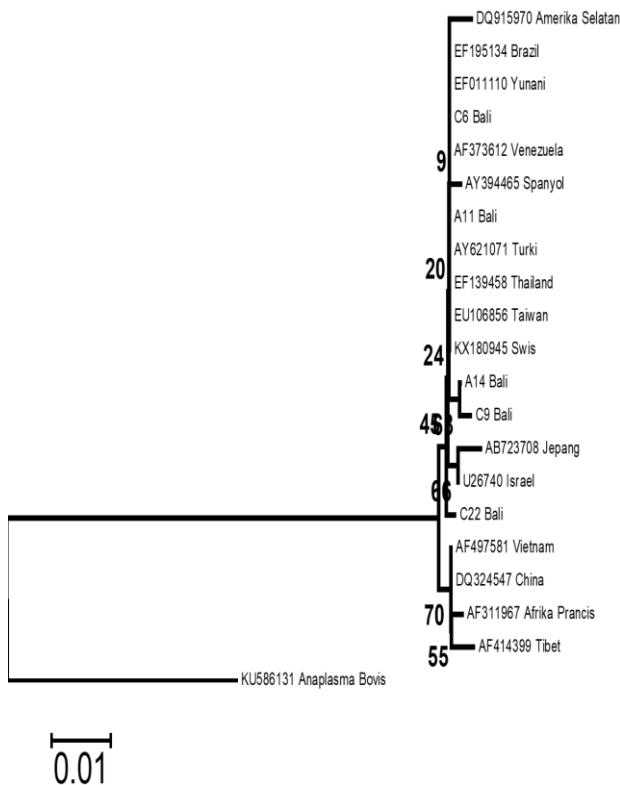

Fig. 2: The evolutionary relationship of species taxa *Ehrlichia* spp. in Bali with *Ehrlichia canis* in the world. Sample code C6 Bali, A11 Bali, A14 Bali, C9 Bali, C22 Bali is a positive sample of *E. canis*.

DISCUSSION

This study shows that the presence of *Ehrlichia* sp. in dogs in Bali can be detected clinically, serologically, and molecularly. The prevalence of *Ehrlichia canis* infection was found to be 58.7% serologically and 30.43% molecularly. The prevalence of infection with *Ehrlichia* spp. has been reported to vary in different parts of the world, as determined by various techniques (Ahmet et al.

2001; Ansari-Mood et al. 2015; Csokai et al. 2017; Azhahianambi et al. 2018; Bunroddith et al. 2018; Piratae et al. 2019; ALhassan et al. 2021). In Indonesia, a study on *Ehrlichia* spp. was performed on dogs in the Jakarta, and west Java, which revealed a prevalence of 12% through serological technique (Upik et al. 2016). Differences in prevalence of *E. canis* infection in different countries can be attributed to differences in detection techniques, and environmental conditions of each region (Ansari-Mood et al. 2015; Perez-Macchi et al. 2019). Based on this premise, we did not analyze veterinary clinic parameters as this study using PCR is the first to be conducted in Indonesia. We planned to achieve an overall picture how is the Ehrlichiosis burden in Bali.

Clinical signs including epistaxis, fever, and anemic mucus membranes were strongly associated with serological detection of *E. canis*; while none of these signs was significantly correlated with PCR detection (Tabel 1). Clinical signs of epistaxis occur in acute stage of *E. canis* infection (Ansari-Mood et al. 2015; Pat-Nah et al. 2015). Epistaxis leads to pale mucous membranes (Ybanez et al. 2016). In this study, 57 dogs showed no clinical signs of epistaxis, but were positive for *E. canis* on serologic test, while eight dogs without clinical signs of epistaxis showed positive result on molecular technique. These dogs were suspected for having the infection at a sub-clinical stage (Ansari-Mood et al. 2015).

Total erythrocytes count was significantly associated with serologic detection, while other hematological parameters including total leucocytes count, total thrombocytes and total hemoglobin were not significantly associated with serologic detection. However, the total erythrocytes, thrombocytes, and hemoglobin level, but not leucocytes, were significantly associated with PCR detection (Table 2). The diagnosis of Ehrlichiosis can be challenging because of different stages of infection with diverse clinical manifestations. *Canine Monocytic Ehrlichiosis* can be suspected in dogs with a history of having lived in an area where Ehrlichiosis was endemic, or in dogs infected with ticks, as well as showing characteristic clinical signs with hematological and biochemical abnormalities in the blood (Harrus and Waner 2011; Waner et al. 2014). The results of this study indicate that there is a relationship between total erythrocytes count and the prevalence of Ehrlichiosis infection. These results are in accordance with the report that anemia and leukopenia could be seen in dogs infected with acute or chronic *E. canis* infection. The dogs infected with ticks and positive for Ehrlichiosis also show thrombocytopenia (Nakaghi et al. 2008; da Silva et al. 2012; Saeng-Chuto et al. 2016; Ybanez et al. 2016; Zhang et al. 2018; Chochlios et al. 2019; Piratae et al. 2019).

The PCR has been reported to be sensitive in detection of *E. canis* (Ansari-Mood et al. 2015). The PCR can detect the parasite prior to the onset of antibody production (Mojgan et al. 2013; Nasari et al. 2013). Phylogenetic analysis (Fig. 2) shows that 16S-RNA sequence found in Bali, is *E. canis*. The Bali *E. canis* was clustered with *E. canis* from South America, Europe, and from Asian countries like Thailand, Taiwan, Japan, and Israel. The sequence was separated with *E. canis* Vietnam, China, Africa, and Tibet.

Conclusion

Infection of *Ehrlichia canis* was detected through clinical, serological and molecular approaches in dogs at Bali, Indonesia. Clinical signs of epistaxis, fever, and pale membrane were strongly associated with serological detection of *E. canis*, while none of these signs was significantly correlated with results of PCR. Total erythrocyte count was significantly associated with serologic detection. The total erythrocytes, thrombocytes, and hemoglobin were significantly associated with PCR. That sekuens 16S-RNA which found in Bali is *E. canis*. *Ehrlichia canis* Bali are one cluster with cluster from South America, Europe, and from Asian countries like Thailand, Taiwan, Japan, and Israel.

Authors' Contributions

IN Suartha and IGM Krisna Erawan conceptualized the study and wrote the manuscript. AA Istri Pradnyandari carried out sample collection and data analyses. IG NK Mahardika gave valuable insights and support in the conduct of the study. All authors finally read and approved the final manuscript.

Acknowledgments

This study was funded by the Institute for Research and Community Service, Udayana University, through Research Grant of the Udayana University, Bali, Indonesia. The authors would like to express their gratitude to Kedonganan Vet Clinic, Seminyak Vet Clinic, Nusa Dua Vet Clinic, Pecatu Vet Clinic, Denpasar Vet Clinic, Ubud Vet Clinic and Dangin Carik Tabanan Vet Clinic for permission and the technical support.

Competing Interests

The authors declare that they have no competing interests.

REFERENCES

- Ahmet U, Miriam P, Nelson O, Haibin H, and Yasuko R, 2001. Molecular and antigenic comparison of *Ehrlichia canis* isolates from dogs, ticks, and a human in Venezuela. *Journal of Clinical Microbiology* 39: 2788-2793. <https://doi.org/10.1128/JCM.39.8.2788-2793.2001>
- Alhassan A, Hove P, Sharma B, Matthew-Belmar V, Karasek I, Lanza-Perea M, Werners AH, Wilkerson MJ, Ganta RR, 2021. Molecular detection and characterization of *Anaplasma platys* and *Ehrlichia canis* in dogs from the Caribbean. *Ticks Tick Borne Dis* 12, 101727. <https://doi.org/10.1016/j.ttbdis.2021.101727>
- Ansari-Mood M, Khoshnegah J, Mohri M, Rajaei SM, 2015. Seroprevalence and Risk Factors of *Ehrlichia canis* Infection among Companion Dogs of Mashhad, North East of Iran, 2009-2010. *J Arthropod Borne Dis* 9: 184-194. PMID: PMC4662790
- Azhahianambi PGJ, and Latha BR, 2018. Evaluation of multiplex PCR assay for detection of *Babesia* spp, *Ehrlichia canis* and *Trypanosoma evansi* in dogs. *Acta Trop* 188: 58-67. <https://doi.org/10.1016/j.actatropica.2018.08.028>
- Bunroddith K, Viseshakul N, Chansiri K, Lieberzeit P, 2018. QCM-based rapid detection of PCR amplification products of *Ehrlichia canis*. *Anal Chim Acta* 1001: 106-111. <https://doi.org/10.1016/j.aca.2017.10.037>
- Cetinkaya H, Matur E, Akyazi I, Ekiz EE, Aydin L, and Toparlak M, 2016. Serological and molecular investigation of *Ehrlichia* spp. and *Anaplasma* spp. in ticks and blood of dogs, in the Thrace Region of Turkey. *Ticks and Tick Borne Diseases* 7: 706-714. <https://doi.org/10.1016/j.ttbdis.2016.02.021>
- Chochlios TA, Angelidou E, Kritsepi-Konstantinou M, Koutinas CK, Mylonakis ME, 2019. Seroprevalence and risk factors associated with *Ehrlichia canis* in a hospital canine population. *Vet Clin Pathol* 48: 305-309. <https://doi.org/10.1111/vcp.12736>
- Csokai J, Klas EM, Heusinger A, Muller E, 2017. [Occurrence of *Ehrlichia canis* in dogs living in Germany and comparison of direct and indirect diagnostic methods]. *Tierarztl Prax Ausg K Kleintiere Heimtiere* 45: 301-307. <https://doi.org/10.15654/TPK-170065>
- da Costa RL, Paulino PG, da Silva CB, Vitari GLV, Peixoto MP, de Abreu APM, Santos HA, Massard CL, 2019. Molecular characterization of *Ehrlichia canis* from naturally infected dogs from the state of Rio de Janeiro. *Braz J Microbiol* 50, 1-12. <https://doi.org/10.1007/s42770-018-0020-7>
- da Silva GC, Benitez Ado N, Giroto A, Taroda A, Vidotto MC, Garcia JL, de Freitas JC, Arlington SH, Vidotto O, 2012. Occurrence of *Ehrlichia canis* and *Anaplasma platys* in household dogs from northern Parana. *Rev Bras Parasitol Vet* 21: 379-385. <https://doi.org/10.1590/S1984-29612012005000009>
- Erawan IGMK, Sumardika IW, Pemayun IGAGP, and dan Ardana IBK, 2017. Case report: Ehrlichiosis in a Kintamani Bali dog. *Indonesia Medicus Veterinus* 6: 71-77. <https://doi.org/10.19087/imv.2017.6.1.71>
- Hadi UK, Soviana S and Pratomo IRC, 2016. Prevalence of ticks and tick-borne diseases in Indonesian dogs. *Journal of Veterinary Science and Technology* 7: 3. <https://doi.org/10.4172/2157-7579.1000330>
- Harrus S and Waner T, 2011. Diagnosis of canine monocytotropic ehrlichiosis (*Ehrlichia canis*): An overview. *Veterinary Journal* 187: 292-296. <https://doi.org/10.1016/j.tvjl.2010.02.001>
- Harrus S, 2015. Perspectives on the pathogenesis and treatment of canine monocytic ehrlichiosis (*Ehrlichia canis*). *Vet J* 204: 239-240. <https://doi.org/10.1016/j.tvjl.2015.04.027>
- Konto M, Tukur SM, Watanabe M, Abd-Rani PAM, Sharma RSK, and Fong LS, 2017. Molecular and serological prevalence of *Anaplasma* and *Ehrlichia* sp. among stray dogs in East Malaysia. *Tropical Biomedicine* 34: 570-575.
- Kottadamane MR, Dhaliwal PS, Singla LD, Bansal BK, Uppal SK, 2017. Clinical and hematobiochemical response in canine monocytic ehrlichiosis seropositive dogs of Punjab. *Vet World* 10, 255-261. <https://doi.org/10.14202/vetworld.2017.255-261>
- Kovacevic MM, Beletic AD, Ilic Bozovic AV, Milanovic Z, Tyrrell P, Buch J, Breitschwerdt EB, Birkenheuer AJ, Chandrashekar R, 2018. Molecular and Serological Prevalence of *Anaplasma phagocytophilum*, *A. platys*, *Ehrlichia canis*, *E. chaffeenses*, *E. ewingii*, *Borrelia burgdorferi*, *Babesia canis*, *B. gibsoni* and *B. vogeli* among Clinically Healthy Outdoor Dogs in Serbia. *Vet Parasitol Reg Stud Reports* 14: 117-122. <https://doi.org/10.1016/j.vprsr.2018.10.001>
- Kubo S, Tateno M, Ichikawa Y, and Endo Y, 2015. A molecular epidemiological survey of *Babesia*, *Hepatozoon*, *Ehrlichia*, and *Anaplasma* infections of dogs in Japan. *Journal of Veterinary Medical Science* 77: 1275-1279. <https://doi.org/10.1292/jvms.15-0079>
- Liu M, Ruttayaporn N, Saechan V, Jirapattharasate C, Vudriko, P, Moumouni PF, Manasa RK, Pritpa SD, Lachhman DS, Baljinder K and Sanjeev KU, 2017. Clinical and hematobiochemical response in canine monocytic ehrlichiosis seropositive dogs of Punjab. *Veterinary World* 10: 255-261. <https://doi.org/10.14202/vetworld.2017.255-261>

- Mojgan N, Sue YL, Mahira W, Reuben SKS, Nadzariah ABYC, and Malaika W, 2013. Molecular detection of *Ehrlichia canis* in dogs in Malaysia. PLOS Neglected Tropical Diseases 7:1 <https://doi.org/10.1371/journal.pntd.0001982>
- Mylonakis ME, Xenoulis PG, Theodorou K, Siarkou VI, Steiner JM, Harrus S, Leontides L, Rallis T, Suchodolski JS, Koutinas CK, Koutinas AF, 2014. Serum canine pancreatic lipase immunoreactivity in experimentally induced and naturally occurring canine monocytic ehrlichiosis (*Ehrlichia canis*). Vet Microbiol 169: 198-202. <https://doi.org/10.1016/j.vetmic.2014.01.008>
- Nair ADS, Cheng C, Ganta CK, Sanderson MW, Alleman AR, Munderloh UG and Ganta RR, 2016. Comparative experimental infection study in dogs with *Ehrlichia canis*, *E. chaffeensis*, *Anaplasma platys* and *A. phagocytophilum*. Plos One 11: e0148239. <http://doi.org/10.1371/journal.pone.0148239>
- Nakaghi ACH, Machado RZ, Costa MT, Andre MR, and Baldani CD, 2008. Canine Ehrlichiosis: Clinical, hematological, serological, and molecular aspects. Ciência Rural 38:766-770. <https://doi.org/10.1590/S0103-84782008000300027>
- Nasari M, Lim SY, Watanabe M, Sharma RS, Cheng NA, Watanabe M, 2013. Molecular detection of *Ehrlichia canis* in dogs in Malaysia. PLoS Negl Trop Dis 7, e1982. <https://doi.org/10.1371/journal.pntd.0001982>
- Obaidat MM, Alshehabat MA, 2018. Zoonotic *Anaplasma phagocytophilum*, *Ehrlichia canis*, *Dirofilaria immitis*, *Borrelia burgdorferi*, and spotted fever group rickettsiae (SFGR) in different types of dogs. Parasitol Res 117, 3407-3412. <https://doi.org/10.1007/s00436-018-6033-1>
- Pat-Nah H, Rodriguez-Vivas RI, Bolio-Gonzalez ME, Villegas-Perez SL, Reyes-Novelo E, 2015. Molecular Diagnosis of *Ehrlichia canis* in Dogs and Ticks *Rhipicephalus sanguineus* (Acari: Ixodidae) in Yucatan, Mexico. J Med Entomol 52, 101-104. <https://doi.org/10.1093/jme/tju010>
- Perez-Macchi S, Pedrozo R, Bittencourt P, and Muller A, 2019. Prevalence, molecular characterization and risk factor analysis of *Ehrlichia canis* and *Anaplasma platys* in domestic dogs from Paraguay. Competitive Immunology, Microbiology and Infectious Diseases 62: 31-39. <https://doi.org/10.1016/j.cimid.2018.11.015>
- Piratae S, Senawong P, Chalermchat P, Harnarsa W and Saechue B, 2019. Molecular evidence of *Ehrlichia canis* and *Anaplasma platys* and the association of infections with hematological responses in naturally infected dogs in Kalasin, Thailand. Veterinary World 12: 131-135. <https://doi.org/10.14202/vetworld.2019.131-135>
- Rucksaken R, Maneeruttanarungroj C, Maswana T, Sussadee M, and Kanbutra P. 2019. Comparison of conventional polymerase chain reaction and routine blood smear for the detection of *Babesia canis*, *Hepatozoon canis*, *Ehrlichia canis*, and *Anaplasma platys* in Buriram Province, Thailand. Veterinary World 12: 700-705. <https://doi.org/10.14202/vetworld.2019.700-705>
- Saeng-Chuto K, Thayananuphat A, Sritrakoon N, Nimsuphan B, 2016. Thrombocytopenia and anemia related to retinal detachment in dogs infected with *Ehrlichia canis* and *Anaplasma platys*. Trop Biomed 33, 519-525. PMID: 33579125
- Sainz A, Roura X, Miró G, Estrada-Peña A, Kohn B, Harrus S, and Solano-Gallego L. 2015. Guideline for veterinary practitioners on canine ehrlichiosis and anaplasmosis in Europe. Parasites and Vectors 8:75. <https://doi.org/10.1186/s13071-015-0649-0>
- Upik KH, Susi S, and Ignasius RCP. 2016. Prevalence of Ticks and Tick-Borne Diseases in Indonesia Dogs. J Veteriner Sci Techno 7. Bogor. Vol 7:3. <https://doi.org/10.4172/2157-7579.1000330>
- Waner T, Nachum-Biala Y, Harrus S, 2014. Evaluation of a commercial in-clinic point-of-care polymerase chain reaction test for *Ehrlichia canis* DNA in artificially infected dogs. Vet J 202: 618-621. <https://doi.org/10.1016/j.tvjl.2014.10.004>
- Ybañez RHD, Ybañez AP, Arnado LLA, Belarmino LMP, Malingin KGF, Cabilete PBC, Amores ZRO, Talle MG, Liu M, and Xuan X, 2018. Detection of *Ehrlichia*, *Anaplasma*, and *Babesia* spp. in dogs of Cebu, Philippines. Veterinary World 11: 14-19. <https://doi.org/10.14202/vetworld.2018.14-19>
- Yuasa Y, Tsai YL, Chang CC, Hsu TH, Chou CC, 2017. The prevalence of *Anaplasma platys* and a potential novel *Anaplasma* species exceed that of *Ehrlichia canis* in asymptomatic dogs and *Rhipicephalus sanguineus* in Taiwan. J Vet Med Sci 79: 1494-1502. <https://doi.org/10.1292/jvms.17-0224>
- Zhang J, Wang J, Wang C, 2018. Complete Genome Sequence of *Ehrlichia canis* Strain YZ-1, Isolated from a Beagle with Fever and Thrombocytopenia. Genome Announc 6. <https://doi.org/10.1128/genomeA.00133-18>